

# Cerebellar Metastases from Prostate Cancer Detected by PET/CT with <sup>18</sup>F-Choline

<sup>18</sup>F-Kolin PET/BT ile Saptanan Prostat Kanserinin Serebellar Metastazları

© Luca Filippi¹, © Antonella Fontana², © Francesco Guerrini³, © Angelo Pompucci³, © Oreste Bagni¹

<sup>1</sup>Santa Maria Goretti Hospital, Nuclear Medicine Unit, Latina, Italy <sup>2</sup>Santa Maria Goretti Hospital, Radiotherapy Unit, Latina, Italy <sup>3</sup>Santa Maria Goretti Hospital, Neurosurgery Unit, Latina, Italy

### **Abstract**

A 76-year-old male, previously submitted enucleation renal-cell carcinoma (pT1) and prostatectomy for prostate cancer (Gleason score 3+5, pT3b pN0 pMx), was submitted to positron emission/computed tomography (PET/CT) with <sup>18</sup>F-choline for restaging due to raised levels of prostate-specific antigen. PET/CT scan showed increased tracer incorporation corresponding to bone metastases in the left ischio-pubic ramus, also revealing 2 areas of increased tracer uptake in the cerebellum, subsequently confirmed by brain magnetic resonance imaging. The patient was urgently submitted to neurosurgery. Post-operative histology was positive for brain metastases from prostate cancer.

Keywords: Prostate neoplasm, positron emission tomography, molecular imaging, neurosurgery, personalized medicine

#### Öz

Daha önce renal hücreli karsinoma (pT1) için enükleasyon ve prostat kanseri nedeniyle prostatektomi (Gleason skoru 3+5, pT3b pN0 pMx) uygulanan 76 yaşındaki bir erkek hasta, prostat spesifik antijen seviyelerinin yükselmesi nedeniyle yeniden evreleme için <sup>18</sup>F-kolin kullanılarak yapılan pozitron emisyon tomografisi/bilgisayarlı tomografiye (PET/BT) gönderildi. PET/BT taraması, sol ischio-pubik ramustaki kemik metastazlarına karşılık gelen radyofarmasötik tutulumunda artış gösterdi. Ayrıca beyincikte 2 alanda radyofarmasötik tutulumunda artış görüldü ve sonrasında uygulanan beyin manyetik rezonans görüntüleme ile doğrulandı. Hasta acilen beyin cerrahisine sevk edildi. Ameliyat sonrası histoloji, prostat kanserinden beyin metastazı için pozitifti.

Anahtar kelimeler: Prostat neoplazmı, pozitron emisyon tomografisi, moleküler görüntüleme, beyin cerrahisi, kişiselleştirilmiş tıp

Address for Correspondence: Luca Filippi MD, Santa Maria Goretti Hospital, Nuclear Medicine Unit, Latina, Italy
Phone: +393921247921 E-mail: l.filippi@ausl.latina.it ORCID ID: orcid.org/0000-0003-4423-5496
Received: 16.04.2021 Accepted: 29.06.2021

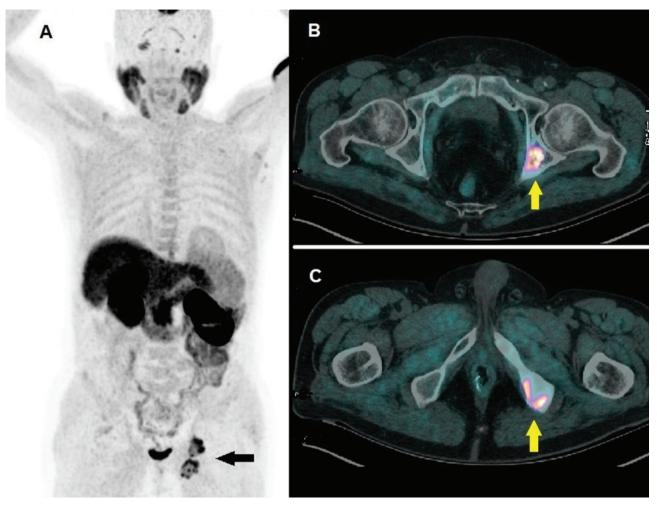

**Figure 1.** In 2003, a 76-year-old male patient was contextually submitted for prostatectomy due to prostate cancer (PCa) (pT3b pN0 pMx) and enucleation of a tumor mass in the right kidney resulted in renal cell-carcinoma (pT1m). He received adjuvant radiotherapy and was then monitored for the following years by clinical and laboratory examination. In 2018, due to raising values prostate-specific antigen (PSA) level, he was submitted to positron emission tomography/computed tomography (PET/CT) with <sup>18</sup>F-choline that was positive for bone metastases. He underwent radiotherapy on the skeletal lesions and started androgen deprivation therapy with complete PSA response. After 12 years, a further progressive increase in PSA level up to a value of 4.8 ng/mL was registered. Therefore, the patient underwent a further PET/CT with <sup>18</sup>F-choline for restaging. Maximum intensity projection demonstrated highly intense tracer incorporation in the bones of the left pelvis (A, black arrow). Fused corresponding axial PET/CT images showed <sup>18</sup>F-choline in the para-acetabular region of the left ischium [B, yellow arrow; standardized uptake value (SUV<sub>max</sub>): 18.8] and in the ipsilateral ischio-pubic ramus (C, yellow arrow, SUV<sub>max</sub>: 11.8).

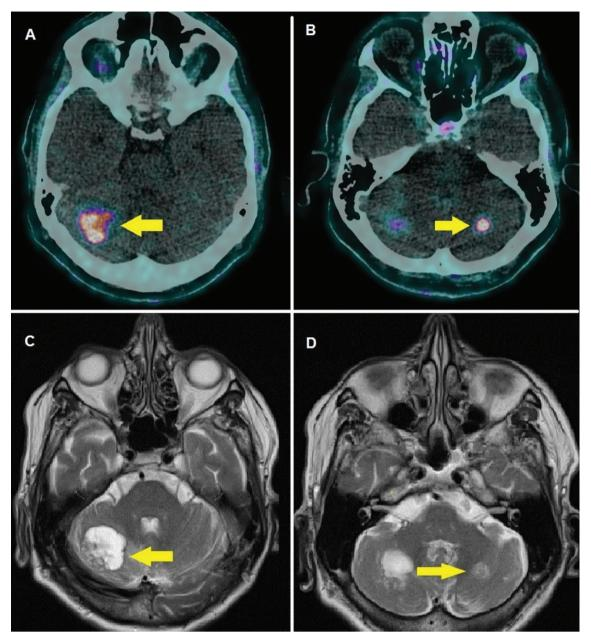

Figure 2. PET/CT images of the cranial region demonstrate 2 unexpected areas of increased tracer uptake in the right (A, yellow arrow; SUV<sub>max</sub>: 7.7) and left (B, yellow arrow; SUV<sub>max</sub>: 8.9) posterior fossa, highly suspected for cerebellar metastases. The patient underwent brain magnetic resonance imaging, whose T2-weighted sequences showed hyperintense lesions in the right cerebellar hemisphere (C, yellow arrow) and in the contralateral one (D, yellow arrow), with maximum transverse diameters of 32 mm and 13 mm, respectively. The subject was promptly submitted to neurosurgery of the largest lesion in the right cerebellar hemisphere. Definitive histology showed a glandular pattern of PSA-positive cells, compatible with PCa brain metastasis. The patient is in good clinical condition, actually undergoing gamma knife on the lesion in the left cerebellar hemisphere. Brain metastases from PCa cancer are rarely reported (1). In a published retrospective study including a large cohort of 2,194 subjects affected by PCa, only 1 case having brain metastases was identified (2). PET/CT with <sup>18</sup>F-choline is routinely used for the imaging of PCa recurrence and monitoring the response to treatment, but it has also been successfully applied for detecting brain tumors (3,4). Gizewska et al. (5) reported the case of a patient, affected by metastatic castration-resistant prostate cancer treated with docetaxel, diagnosed with brain metastases through <sup>18</sup>F-choline PET/CT, although a histological confirmation was not obtained. It must be highlighted that, in contrast with the case described in the aforementioned paper, our patient was chemotherapy-naïve and completely asymptomatic for both bone pain and neurological signs. Furthermore, aside PCa, our patient had undergone surgery for renal-cell carcinoma, thus neurosurgery and subsequent histology was crucial to achieve an unambiguous diagnosis. Our report highlights that when reading PET/CT scans with <sup>18</sup>F-choline, particular attention should be paid to brain evaluation, for th

### **Ethics**

**Informed Consent:** Each patient must sign a written consent authorizing the use of anonymous data for research purpose before performing PET/CT scan.

Peer-review: Externally peer-reviewed.

## **Authorship Contributions**

Surgical and Medical Practices: L.P., A.F., F.G., A.P., O.B., Concept: L.P., A.F., F.G., A.P., O.B., Design: L.P., A.F., F.G., A.P., O.B., Data Collection or Processing: L.P., A.F., F.G., A.P., O.B., Analysis or Interpretation: L.P., A.F., F.G., A.P., O.B., Literature Search: L.P., A.F., F.G., A.P., O.B., Writing: L.P., A.F., F.G., A.P., O.B.

**Conflict of Interest:** No conflict of interest was declared by the authors.

**Financial Disclosure:** The authors declared that this study received no financial support.

### References

- Estebanez J, Teyrouz A, Gutierrez MA, Linazasoro I, Belloso J, Cano C, Peralta JM, Sanz JP. Natural history of prostate cancer. Arch Esp Urol 2014;67:383-387.
- Macedo J, Carneiro E, Ferreira D, Verdelho A, Afonso LP, Maurício J, Silva SM, Arantes M. Neuroimaging analysis of rare brain metastases from prostate cancer: PS171. Porto Biomed J 2017;2:220.
- 3. Filippi L, Basile P, Schillaci O, Bagni O. The Relationship between total lesion activity on 18F choline positron emission tomography-computed tomography and clinical outcome in patients with castration-resistant prostate cancer bone metastases treated with 223Radium. Cancer Biother Radiopharm 2020;35:398-403.
- Treglia G, Muoio B, Trevisi G, Mattoli MV, Albano D, Bertagna F, Giovanella L. Diagnostic performance and prognostic value of PET/CT with different tracers for brain tumors: a systematic review of published meta-analyses. Int J Mol Sci 2019;20:4669.
- Gizewska A, Witkowska-Patena E, Stembrowicz-Nowakowska Z, Buraczewska A, Dziuk M. Brain metastases in patient with prostate cancer found in 18F-choline PET/CT. Nucl Med Rev Cent East Eur 2015;18:39-41.