The Role of Myocardial Perfusion Gated SPECT Study in Women with Coronary Artery Disease: A Correlative Study

Koroner Arter Hastalığı Olan Kadınlarda Gated SPECT Miyokard Perfüzyon

Sintigrafisinin Rolü: Korelatif Çalışma

Erdal Nihat Akalın¹, Olga Yaylalı², Fatma Suna Kıraç², Doğangün Yüksel², Mustafa Kılıç³

¹Denizli State Hospital, Department of Nuclear Medicine, Denizli, Turkey ²Pamukkale University Medical Faculty, Department of Nuclear Medicine, Denizli, Turkey ³Pamukkale University Medical Faculty, Department of Cardiology, Denizli, Turkey

Abstract

Objective: We aimed to evaluate the role of gated myocardial perfusion SPECT (MPS) and to investigate whether only the invasive coronary angiography (CAG) is sufficient in the diagnosis of the coronary artery disease (CAD) in women.

Material and Methods: Sixty-four women (62±10 years) with known CAD were included in this study. They had echocardiography (ECHO), stress/rest gated MPS and invasive CAG. Coronary stenosis as of > 50 % in invasive CAG was accepted as significant. Gated MPS data were compared with invasive CAG and ECHO.

Results: Invasive CAG results were abnormal in 34 patients, and normal in 30 cases. Myocardial ischemia was detected by gated MPS in 22/ 30 cases with normal invasive CAG, 6 had mild coronary stenosis in major coronary arteries ranging from 30% to 50% in invasive CAG. 16/ 22 women were diagnosed as metabolic syndrome according to MetSend Diagnostic Criteria and only 8 of 30 patients with normal invasive CAG had false positive MPS data on the reevaluation by a nuclear cardiologist.

Conclusion: We think that invasive coronary angiography method is not sufficient alone in the diagnosis of CAD in women. Gated MPS study is recommended to achieve the final decision for myocardial ischemia in the cases with CAD and raw data must always be evaluated to avoid attenuation artifacts. *(MIRT 2012;21:69-74)*

Key words: Atherosclerosis, myocardial perfusion imaging, Metabolic Syndrome, coronary artery disease

Özet

Amaç: Kadınlarda koroner arter hastalığının tanısında gated miyokardiyal perfüzyon SPECT (MPS) rolünü ve invaziv koroner anjiyografinin (KAG) tek başına yeterli olup olmadığını değerlendirmeyi amaçladık.

Gereç ve Yöntemler: Bilinen koroner arter hastalığı olan 64 kadın (62±10 yıl) çalışmaya dahil edildi. Tüm hastaların ECHO, egzersiz / istirahat gated MPS ve invaziv KAG yapılmıştı. İnvaziv KAG'de koroner darlığı >50% ciddi hastalık olarak kabul edildi. Gated MPS verileri, invaziv KAG ve ECHO verileri ile karşılaştırıldı.

Bulgular: İnvaziv KAG sonuçları 34 hastada anormaldi ve 30 hastada normaldi. Koroner anjiyografisi normal olan 30 hastanın 22'sinde gated MPS ile miyokardiyal iskemi saptandı, bunların 6 tanesinin %30 ile 50 arası hafif koroner darlığı vardı. On altı hasta MetSend tanı kriterlerine göre metabolik sendrom tanısı aldı. Nükleer kardiyolog tarafından yeniden değerlendirmede koroner anjiyografisi normal bulunan 30 hastanın 8'inde MPS verisi yalancı pozitif rapor edildi.

Sonuç: Biz, kadınlarda koroner arter hastalığının tanısında invaziv koroner anjiyografi metodunun tek başına etkin olmadığını düşünüyoruz. Koroner arter hastalığı olan vakalarda miyokart iskemisi kesin tanısı gated MPS çalışması ile konulmalıdır ve atenüasyon artefaktları açısından ham data görüntüleri daima değerlendirilmelidir. *(MIRT 2012;21:69-74)*

Anahtar kelimeler: Ateroskleroz, miyokard perfüzyon görüntülenmesi, Metabolik Sendrom, koroner arter hastalığı

Address for Correspondence: Olga Yaylalı MD, Pamukkale University Medical Faculty, Department of Nuclear Medicine, Denizli, Turkey Phone: +90 258 444 07 28–1157 E-mail: olgataskaya@yahoo.com

Received: 23.05.2012 Accepted: 10.07.2012

Molecular Imaging and Radionuclide Therapy, published by Galenos Publishing.

Introduction

The incidence of coronary artery disease (CAD) in women increases in the postmenopausal period and becomes equal with men at 60 years of age. It is known that CAD symptoms in women are frequently confused with non-cardiac symptoms and most of the cases are misdiagnosed in emergency units. In western population, two thirds of women who die suddenly from coronary heart disease have no previous history of CAD (1-5). Although the risk factors for CAD are similar in both genders, the risk ratio increases by three-fold for women with systemic diseases such as diabetes mellitus, high LDL cholesterol and obesity. Due to these factors, metabolic syndrome tends to increase with age in women. Additionally, a history of smoking and the use of oral contraceptives are important risk factors for CAD (1,6). In recent years, particularly younger female patients, experienced better improvements than men in hospital mortality after MI. The authors stated that this improvement was largely related to temporal changes in risk profiles (7.8).

Invasive coronary angiography (CAG) is a widely performed procedure in the diagnosis of CAD because treatment is also possible in the same session if a severe occlusion is detected (2,9). However, invasive CAG in the diagnosis of CAD does have a limited importance in female population because of smaller heart size and much thinner epicardial vessels than men (1,10). Therefore, the definition of the severity of luminal obstruction in the thin vessels are too difficult and tricky. Additionally, defining the degree of stenosis in invasive CAG is dependent on operator experience and does not give information about myocardial perfusion. As previously reported, invasive CAG is not adequate to differentiate metabolic syndrome or microvascular disorders yet (11,12,13). To determine regional myocardial perfusion abnormalities and help diagnose metabolic syndrome, MPS study is a valuable method but soft tissue attenuations on scintigraphic images are major limitations. Breast tissue frequently results in ischemic findings especially at anterior and anteroseptal segment in women and generally accepted as false positive regarding to angiography reports (14,15). In these cases, adding gated imaging to MPS study increases the diagnostic accuracy (4,15,16,17,18). On the gated images, left ventricular (LV) wall motion abnormality and decreased systolic thickening at the segment having reduced perfusion show CAD (9,16).

In this study, we aimed to evaluate the role of gated MPS study in the diagnosis of CAD in female patients with myocard perfusion abnormality and second goal is to investigate if the invasive coronary angiography was sufficient alone particularly when the patients have metabolic syndrome.

Materials and Methods

Sixty-four women who were admitted to our department in the last 3 years with typical angina pectoris, abnormal exercise ECG findings or the inability to perform the treadmill exercise test were enrolled in this retrospective study. All subjects had myocardial ischemia and/or infarction in any left ventricular myocardial segment and underwent invasive CAG within four weeks. Left ventricular systolic function (wall motion and systolic thickening) had also been assessed by 2D Doppler echocardiography (ECHO). All MPS images and gated studies were reevaluated by a nuclear cardiologist.

Patients' demographic data are summarized in Table 1. The mean age was 62 ± 10 years. In daily practice, all patients are informed about the procedures and radiopharmaceuticals that will be used, and informed consent form is signed by the patients or their relatives.

Gated MPS

All subjects were instructed to discontinue their medications, such as long-acting nitrates, calcium channel blockers and beta blockers, at least 48 hours before the MPS study according to nuclear cardiology procedure (19,20). At least 12 hours fasting period was requested prior to the test. Stress (treadmill or pharmacological) and rest images were obtained at 45 to 60 mins after radiopharmaceutical injection (99mTc-MIBI or 99mTc-tetrofosmin) according to MPS acquisition guidelines for two day stress/rest myocardial perfusion gated SPECT studies (19,20).

Gated MPS images were obtained with a CamStar AC/T gamma camera (GE-Milwaukee, WI, USA) equipped with LEGP collimator. The raw data was cinematically evaluated for attenuation and motion artifacts, after that, reconstructed stress and rest slices were simultaneously interpreted. Finally, left ventricular regional wall motion and myocardial systolic thickening were evaluated on stress gated images. If there is wall motion abnormality and/or decreased systolic thickening in the myocardial segment having reduced perfusion, this was accepted as true ischemia and if otherwise, not. Motion correction was not needed in any of the cases.

Invasive CAG Protocol

Coronary angiography was performed through the femoral artery using the standard Judkins technique in the catheter laboratory of Pamukkale University Medical Faculty, Dept. of Cardiology. Vessel diameter, minimal lumen diameter and the percentage of luminal stenosis were measured using an automated analytic system. Cine-images were evaluated by an experienced cardiologist and lesions over 50% were considered serious coronary stenosis.

Doppler ECHO

Standard and pulsed Doppler tissue ECHO examinations were performed in all cases using a Vivid 7 ultrasound machine (GE Vingmed, Milwaukee, WI, USA) with a 2.5-MHz phased array probe). Left ventricular wall motion and myocardial thickenning were visually evaluated by more than one cardiologist.

Results

According to invasive CAG results, stenosis of >50% in any vessel (single or multiple) was observed in 34 of 64 women with ischemic gated MPS. In this group, there were a single vessel coronary artery lesion in 18 (53%); 2-vessel disease in 11 (32%), and 3-vessel disease in 5 (15%) patients. Thirty patients were accepted as normal through coronary angiographic evaluation (Table 2).

Myocardial ischemia was detected on gated MPS images in 22 of 30 cases with normal invasive CAG report. Six of the 22 cases had mild coronary artery stenosis ranging from 30% to 50% in invasive CAG, and the MPS results were matched with invasive CAG findings.

Table 1. Cases' demographic data	(n=64)
Mean age (year)	62±10
Obesity	28 (43.8%)
Overweight cases	27 (42.2%)
Normal weight	9 (14.1%)
Typical angina pectoris	57 (89%)
Stent history	2 (3.1%)
By-pass history	9 (14%)
Hypertension	53 (82.8%)
Smoking	3 (4.7%)
Family history	22 (34. 4%)
Hyperlipidemia	41 (64.1%)
Diabetes Mellitus	29 (45.3%)
Menopause	54 (84.4 %)
LBBB	4 (6.2%)
Myocardial infarction	7 (10.9%)

Table 2. The number of patients of all 3 modalities: Gated MPS,ECHO and invasive CAG

Invasive CAG	Gate Normal	d MPS Abnormal	ECI Normal	HO Abnormal
Normal (n=30)	8	22	30	0
Abnormal (n=34)	0	34	9	25

Unsignificant stenoses were observed in the LAD in 4 cases and in the RCA in 2 cases. These 6 cases had at least two of 4 risk factors (hypertension, hyperlipidemia, diabetes mellitus, obesity, menopause) and also family history. In

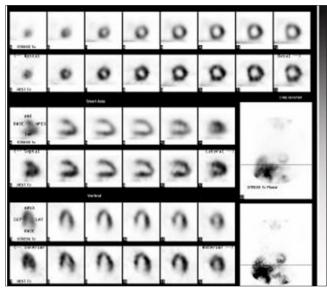

Figure 1. ^{99m}Tc-MIBI gated MPS images belonging to a case with metabolic syndrome are presented here. A 52 year old female patient had stable angina pectoris, hypertension, diabetes mellitus and positive treadmill exercise test. On two day gated MPS study, anterior and anteroseptal ischemia were determined. In unprocessed data, none breast tissue artifact was detected. Coronary arteries were reported as totally normal by angiography

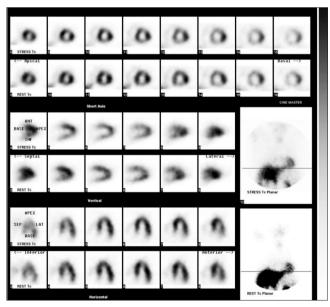

Figure 2. A case for false positive gated MPS study. Normal treadmill exercise test was obtained in a 51 year old female with unstable angina pectoris, hypertension and obesity. Apical and anterior wall perfusion defects were detected in 99mTc-MIBI gated MPS study although invasive coronary angiography results were normal. However, breast attenuation artifact on both stress and rest raw data were observed. Therefore, MPS result was accepted as false positive

these cases, decreased myocardial perfusion was accepted as true ischemia because no soft tissue attenuation artifact was detected in unprocessed data, and ischemic segments were compatible with the localization of mild stenotic lesions on invasive CAG.

Remaining 16/22 cases who had abnormal myocardial perfusion and function but had normal invasive CAG (Figure 1) were defined as endothelial dysfunction secondary to metabolic syndrome. Metabolic syndrome is determined according to the MetSend diagnostic criteria based on having at least three of the following ones: 1) BMI \geq 30 kg/m², 2) Diabetes mellitus which is defined being on the usage of antidiabetic medication or having fasting glucose of \geq 126 mg/dl, 3) hypertension, 4) hyperlipidemia (fasting triglycerides \geq 150 mg/dl and HDL <50 mg/dl) and 5) hormonal changes (menopause) (21,22). None of them had attenuation artifacts on MPS images. Eight of them (50%) were obese; 10 (60%) had hyperlipidemia; 7 (44%) had diabetes mellitus (DM), 12 (75%) had hypertension and 14 (88%) were in menopause.

Reduced myocardial perfusion was observed in 8/30 patients (5 in anterior wall and 3 in septum) who had completely normal invasive CAG. In these 8 cases breast attenuation effect was identified on raw data and gated analyses were completely normal at the second evaluation by nuclear cardiologist. Therefore, they were accepted as false positive cases (Figure 2). Looking at body mass index (BMI), obesity was detected in 3 of them.

Regarding LV wall motion, gated MPS results were unmatched with ECHO findings in 9 of 34 cases having greater than 50% of coronary stenosis, and in 22 of 30 cases without any significant stenotic lesion on invasive CAG. All of the patients had normal ECHO findings in unstenotic group. In stenotic group, ECHO results were normal while gated MPS findings were abnormal in 9/34 cases. Matched gated MPS and ECHO findings were found for remained cases in both groups (Table 2).

Normal myocardial systolic thickening was detected in all cases which had normal wall motion on both gated MPS study and ECHO. Otherwise, cases with abnormal wall motion on ECHO and gated study showed decreased systolic thickening.

Discussion

Macrovascular and/or microvascular pathologies cause myocardial perfusion abnormalities which result in LV dysfunction related with the extension and severity of stenotic lesions. Impairment in the LV blood supply and functions can be evaluated by several methods. Treadmill exercise test is the most widely used as a screening test for CAD, but its sensitivity and specificity are low and LV functions can not be evaluated (23). Second preferred test is ECHO because it is an easily applicable, mobile bedside test and there is no radiation exposure risk. Dobutamine ECHO also evaluates biventricular wall motions and systolic thickening besides cardiac volumes under stress (24,25). But, it has limited value in the assessment of myocardial perfusion abnormalities even some microbubble materials are being used intravenously during test. Recently, tissue Doppler technique has been developed to objectively quantify global and regional myocardial systolic and diastolic functions altered by changes in the myocardial blood flow during baseline and stress. But, the confounding effects of cardiac translational motion and passive pathological tethering effect are important limitations which are recently removed with the assessment of strain and strain rate (26). Although these non-invasive tests are available in the most cardiac centers, coronary angiography is still the most preferred test in the diagnosis of atherosclerotic heart disease. Angiography gives detailed anatomic information about atheroma plaques where they localized and what the occlusion severity and extension are. Generally, invasive CAG performed in women may not detect atherosclerotic lesions because atheroma plagues tend to be more diffuse around the arterial wall throughout the vessel and also the coronary arteries are smaller in females. Therefore, definition of coronary lesions are much more difficult even if a severe atheroma plague is present (3,10). Another risk in women is that non-occlusive atheroma plagues may cause total occlusion on stress and sudden cardiac death (7,27). That's why, women are accepted as high-risk group in terms of CAD and sudden cardiac death (3,5) and assessment of coronary blood supply to LV myocardium becomes much important in this group. While myocardial perfusion can not be directly evaluated by ECHO or invasive CAG, nuclear cardiac imaging tests provide simultaneous assessment of myocardial perfusion and LV function (24,27). So, defining true myocardial ischemia on the basis of transient regional wall motion abnormalities related to ischemic LV dysfunction is possible (28,29). The good agreement between stress ECHO and gated MPS studies has been reported regarding segmental wall motion analysis (25).

In this present study, 25 cases of 56 (all had coronary stenosis greater than 50% on invasive CAG images) showed abnormal wall motion on both stress gated MPS and rest ECHO studies. In addition, 9 cases of 34 in abnormal invasive CAG group with abnormal wall motion on gated MPS had normal wall motion on rest ECHO. We thought that this difference might have arised from the gated MPS results which were obtained under stress however the ECHO results were obtained in the rest (baseline) position. Baseline transthorasic ECHO can diagnose real normal cases

but mild left ventricular dysfunction may not be truly determined. It was presented in a comparative study with MPS, that the accuracy of myocardial ECHO results were improved during adenosine stress (30). The coronary flow reserve was altered in patients who underwent gated MPS with dipyridamole exercise test and due to this alteration myocardial ischemia was observed by gated MPS. These ischemic findings and the related wall motion abnormalities may not be observed by invasive CAG and also baseline ECHO analysis (30,31). Additionally, test results may be changed related with the patent's cardiac conditions at the time of tests (time difference is 1 to 4 weeks). We think that gated MPS results are true because they had significant coronary artery lesions and that this discrepancy may be related with the axis of the heart, cardiac translational motion, passive pathological tethering effect on transthorasic ECHO. It may also be related to the interobserver variations due to operator experience causing different results in ECHO. It is known that these are the most important limitations of transthorasic ECHO method (26,28,30).

Among our study population, 6 patients had ischemic findings on gated MPS accompanied with less than 50% stenosis on invasive CAG. Coronary lesion was detected in LAD in 4 patients and RCA in 2 cases. Similar to our results, Sanlı et al. (32) and Adamu et al. (10) reported that myocardial perfusion defects on MPS study were related with true ischemia localising on where insignificant stenosis was detected by invasive CAG, and stated that, stress MPS has incremental predictive value for future events in patients without significant CAD. Gated MPS is a useful test to determine especially metabolic syndrome and/or microvascular disease in women who are admitted with atypical cardiac symptoms (10,12,32). Gated study provides that myocardial perfusion defects and functional abnormalities can be simultaneuosly evaluated and attenuation artifacts can be differentiated from real perfusion abnormality. Breast tissue is the most common organ causing artifact in MPS images of women (16,33). Similarly with previous reports, breast attenuation was observed in 8 cases with ischemia at the anterior and septal walls in our study. These cases were accepted as false ischemia, only 3 of them were obese.

Other important disorder is metabolic syndrome in women. In our presented study, metabolic syndrome was diagnosed in 16 of the 30 cases based on the MetSend diagnostic criteria (21,22). Most of them were in the postmenopausal period and hypertensive (88% and 75%, respectively). Almost a half of them were obese, diabetic and hyperlipidemic. These cases were asymptomatic and had no significant artery lesions on invasive CAG. But, all of them had abnormal gated MPS findings. Our findings are matched with previously published reports (1,2,3,4,5,6).

Finally, we suggest that female population should be carefully evaluated for diagnosing CAD. Coronary angiography without gated MPS is not efficient alone in the diagnosis of ischemic heart disease in women. Also, baseline ECHO may not detect transient LV dysfunction resulting from mild to severe ischemia under stress and operator dependency is the major limitation. The gated MPS study will be useful in this risky group to define a reduced myocardial perfusion, and raw data must be evaluated to avoid attenuation artifacts. In the presence of ischemic findings on gated MPS images without severe stenotic lesion on invasive CAG images, CAD is suggested for diagnosis.

Study limitations: Our study population is not large in this retrospective study. Total 97 females with invasive coronary angiography who are admitted for myocardial perfusion study were evaluated. But, 33 cases were excluded from our study because MPS scan was performed without gated procedure. The gated MPS scan was performed for the remaining 64 patients. Second limitation is that we did not find sensitivity, spesificity, PPV and NPV values because study population is not sufficient for reliability.

References

- 1. Wenger NK. Preventing Cardiovascular Disease in Women: An Update. Clin Cardiol 2008;31:109-113.
- Shaw LJ, Miller DD, Romeis JC, Kargl D, Younis LT, Chaitman BR. Gender differences in the noninvasive evaluation and management of patients with suspected coronary artery disease. Ann Intern Med 1994;120:559-566.
- Friedmann TD, Grene AC, Iskandrian AS, Hakkı AH, Kane SA, Segal BL. Exercise Thallium-201 myocardial scintigraphy in women: correlation coronary arteriography. Am J Cardiol 1982;49:1632-1637.
- Naidoo VV. Review of gated SPECT imaging in women with suspected coronary heart disease. J Nucl Cardiol 2006;13:474-479.
- Vaccarino V, Krumholz HM, Berkman LF, Horwitz RI. Sex differences in mortality after myocardial infarction: is there evidence for an increased risk for women? Circulation 1995; 91:1861-1871.
- 6. Onat A. The cardiac disease prevalence in adults, new coronary events and death rate. Editor: Onat A. TEKHARF The cardiac health of turkish population. İstanbul, ARGOS 2005; 20-27.
- 7. Schwartz JB. Sudden cardiac death among women in the United States. Circulation 2003; 108:e153.
- Vaccarino V, Parsons L, Peterson ED, Rogers WJ, Kiefe CI, Canto J. Sex differences in mortality after acute myocardial infarction: changes from 1994 to 2006. Arch Intern Med 2009; 169:1767-1774.
- Litwin SE, Priester TC. Diagnosing coronary artery diasease in women: an update on cardiac imaging modalities. Obstet Gynecol 2010; 115:156-169.
- Adamu U, Knollmann D, Almutairi B, Alrawashdeh W, Deserno W, Vogt F, Kleinhans E, Schäfer WM, Hoffmann R. Stres/rest myocardial perfusion scintigraphy in patients without significant coronary artery disease. J Nucl Cardiol 2010; 17:38-44.

- 11. Crea F, Lanza GA. Angina pectoris and normal coronary arteries: cardiac syndrome X. Heart 2004;90:457-463.
- Susam I, Yaylali YT, Dursunoglu D, Göksoy H, Oztürk M, Yaylali O, Semiz E. Decreased plasma adiponectin concentrations in patients with syndrome X. Acta Cardiol 2010; 65:217-220.
- Lin JŴ, Hwang JJ, Dai DF, Tseng YZ. Using structural equation model to illustrate the relationship between metabolic risk factors and cardiovascular complications in Taiwan. Eur J Cardiovasc Prev Rehabil 2006;13:633-639.
- Araujo W, DePuey EG, Kamran M, Undavia M, Friedman M. Artifactual reverse distribution pattern in myocardial perfusion SPECT with technetium-99m sestamibi. J Nucl Cardiol 2000;7:633-638.
- Wolak A, Slomka PJ, Fish MB, Lorenzo S, Berman DS, Germano G. Quantitative diagnostic performance of myocardial perfusion SPECT with attenuation correction in women. J Nucl Med 2008;49:915-922.
- Taillefer R, De Puey EG, Udelson JE, Beller GA, Latour Y, Reeves F. Comparative diagnostic accuracy of TI-201 and Tc-99m Sestamibi SPECT imaging (Perfusion and ECG-Gated SPECT) in Detecting Coronary Artery Disease in Women. J Am Coll Cardiol 1997;29:69-77.
- Fleischmann S, Koepfli P, Namdar M, Wyss CA, Jenni R, Kaufmann PA. Gated (99m)Tc-tetrofosmin SPECT for discriminating infarct from artifact in fixed Gated myocardial perfusion defects. J Nucl Med 2004;45:754-759.
- Bavelaar-Croon CD, Atsma DE, van der Wall EE, Dibbets-Schneider P, Zwinderman AH, Pauwels EK. The additive value of gated SPET myocardial perfusion imaging in patients with known and suspected coronary artery disease. Nucl Med Commun 2001;22:45-55.
- Hesse B, Tagil K, Cuocolo A, Anagnostopoulos C, Bardies M, Bax J, Bengel F, Busemann Sokole E, Davies G, Dondi M, Edenbrandt L, Franken P, Kjaer A, Knuuti J, Lassmann M, Ljungberg M, Marcassa C, Marie PY, McKiddie F, O'Connor M, Prvulovich E, Underwood R, van Eck-Smit B; EANM/ESC Group. EANM/ESC procedural guidelines for myocardial perfusion imaging in nuclear cardiology. Eur J Nucl Med Mol Imaging 2005;32:855-897.
- Strauss HW, Miller DD, Wittry MD, Cerqueira MD, Garcia EV, Iskandrian AS, Schelbert HR, Wackers FJ, Balon HR, Lang O, Machac J. Procedure Guideline for Myocardial Perfusion Imaging 3.3. J Nucl Med Technol 2008;36:155-161.
- Erbel R, Bockisch A, Kearney P, Haude M, Schumann D, Zamorano J, Rupprecht HJ, Meyer J. Value of intracoronary ultrasound and doppler in the differentation of angiographically normal coronary arteries: a prospective study in patients with angina pectoris. Eur Heart J 1996;17:880-889.
- Grundy SM, Brewer HB, Cleeman JI, Smith SC, Lenfant C. Definition of Metabolic Syndrome. Report of the National Heart, Lung, and Blood Institute/American Heart Association Conference on Scientific Issues Related to Definition. Circulation 2004;109:433-438.

- 23. Shaw LJ, Hachamowitch R, Iskandrian AE. Treadmill test scores: attributes and limitations. J Nucl Cardiol 1997;4:74-78.
- 24. Gjertsson P, Ekberg S, Lomsky M, Gan LM, Edenbrandt L. Evaluation of new automated gated-SPECT and echocardiographic methods for calculating left ventricular volumes and ejection fraction. Int J Cardiol 2009;136:171-177.
- Nichols K, Lefkowitz D, Faber T, Folks R, Cooke D, Garcia EV, Yao SS, DePuev EG, Rozanski A. Echocardiographic Validation of Gated SPECT Ventricular Function Measurements. J Nucl Med 2000;41:1308-1314.
- 26. Özer N. The role of Doppler echocardiography in the evaluation of myocardial ischemia and regional function abnormalities in patients with coronary artery disease. Anatol J Cardiol 2008;8:23-28.
- Cerci MSJ, Cerci JJ, Cerci RJ, Neto CCP, Trindade E, Delbeke D, Cunha CLP, Vitola JP. Myocardial Perfusion Imaging Is a Strong Predictor of Death in Women, JACC Cardiovasc Imaging 2011;4:880-888.
- Johnson LL, Verdesca SA, Aude WY, Xavier RC, Nott LT, Campanella MW, Germano G. Postischemic Stunning Can Affect Left Ventricular Ejection Fraction and Regional Wall Motion on Post-Stress Gated Sestamibi Tomograms. J Am Coll Cardiol 1997; 30:1641-1648.
- 29. Emmett L, Ng A, Ha L, Russo R, Mansberg R, Zhao W, Chow SV, Kritharides L. Comparative assessment of rest and post-stress left ventricular volumes and left ventricular ejection fraction on gated myocardial perfusion imaging (MPI) and echocardiography in patients with transient ischaemic dilation on adenosine MPI: Myocardial stunning or subendocardial hypoperfusion? J Nucl Cardiol 2012;19:235-42.
- 30. Abdelmoneim SS, Bernier M, Dhoble A, Moir S, Hagen ME, Ness SA, Pellikka PA, Abdel-Kader SS, Mulvagh SL. Diagnostic accuracy of contrast echocardiography during adenosine stress for detection of abnormal myocardial perfusion: a prospective comparison with technetium-99m sestamibi single-photon emission computed tomography. Heart Vessels 2010; 25:121-130.
- Johnson LL, Verdesca SA, Aude WY, Xavier RC, Nott LT, Campanella MW, Germano G. Postischemic stunning can affect left ventricular ejection fraction and regional wall motion on poststress gated sestamibi tomograms. J Am Coll Cardiol 1997; 30:1641-1648.
- 32. Sanlı Y, Turkmen C, Tokmak H, Mudun A, Oflaz H, Umman B, Cantez S. The myocardial perfusion defect localizations in the patients with normal coronary angiography and the relationship between the risk factors for coronary artery disease. İstanbul Tıp Fakültesi Dergisi 2005; 68:1-5.
- De Puey EG, Rozanski A. Using gated technetium-99m-sestamibi SPECT to characterised fixed myocardial defects as infarct or artifact. J Nucl Med 1995;36:952-955.